

Imaging of
Tuberculosis

Hadi Majidi MD.

Radiologist

Pulmonary Tuberculosis

Primary Tuberculosis

Postprimary Tuberculosis

Primary Tuberculosis



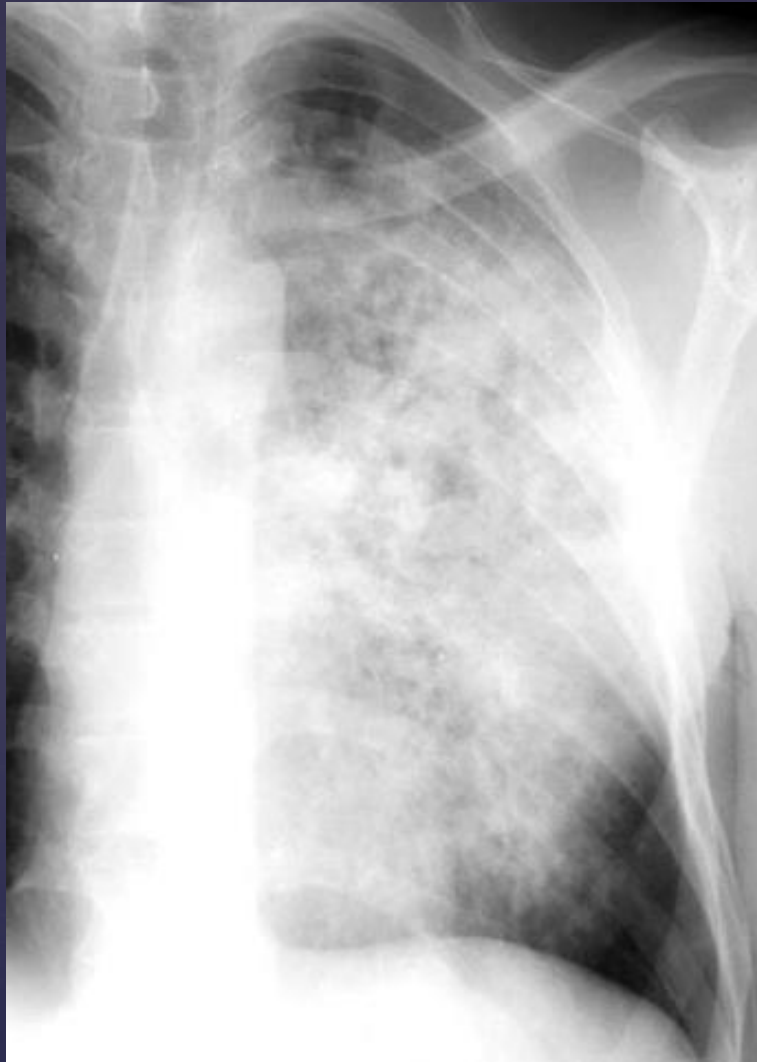

Parenchymal Disease



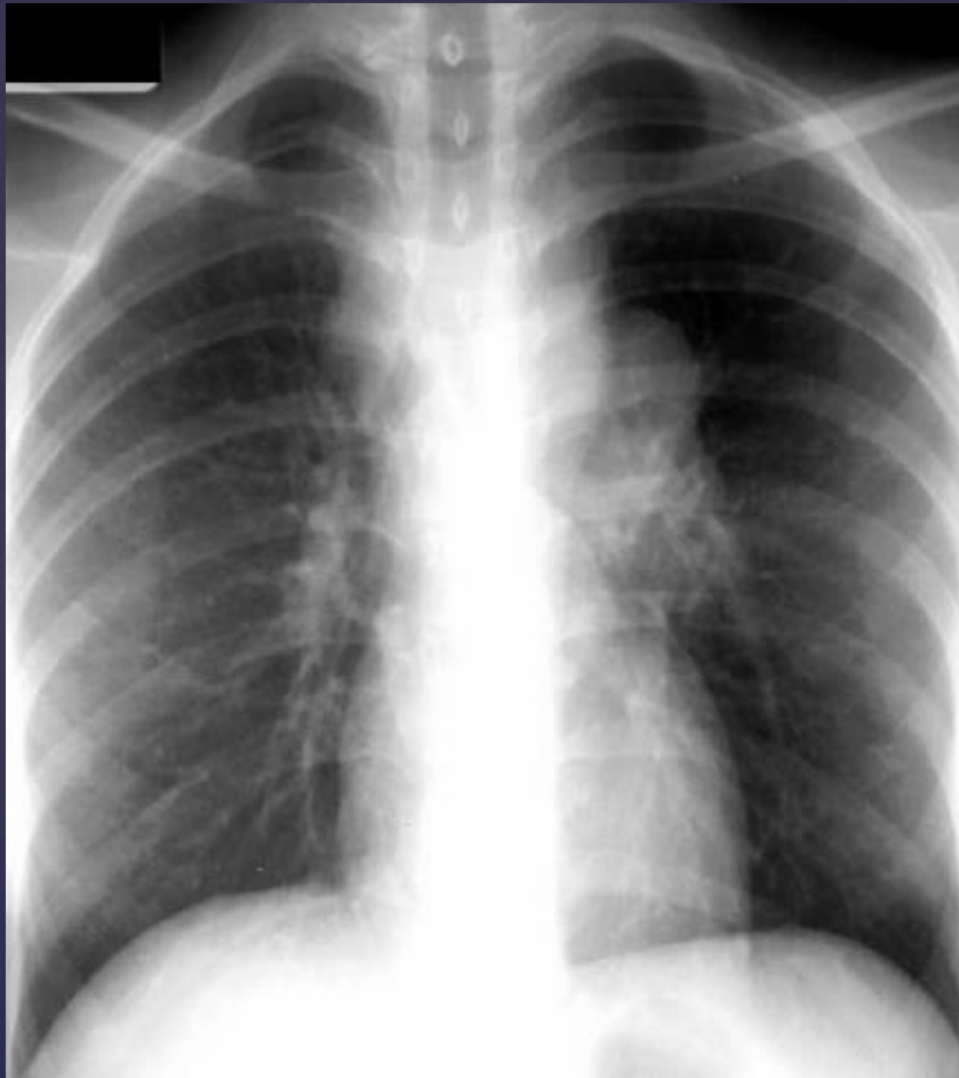

Lymphadenopathy



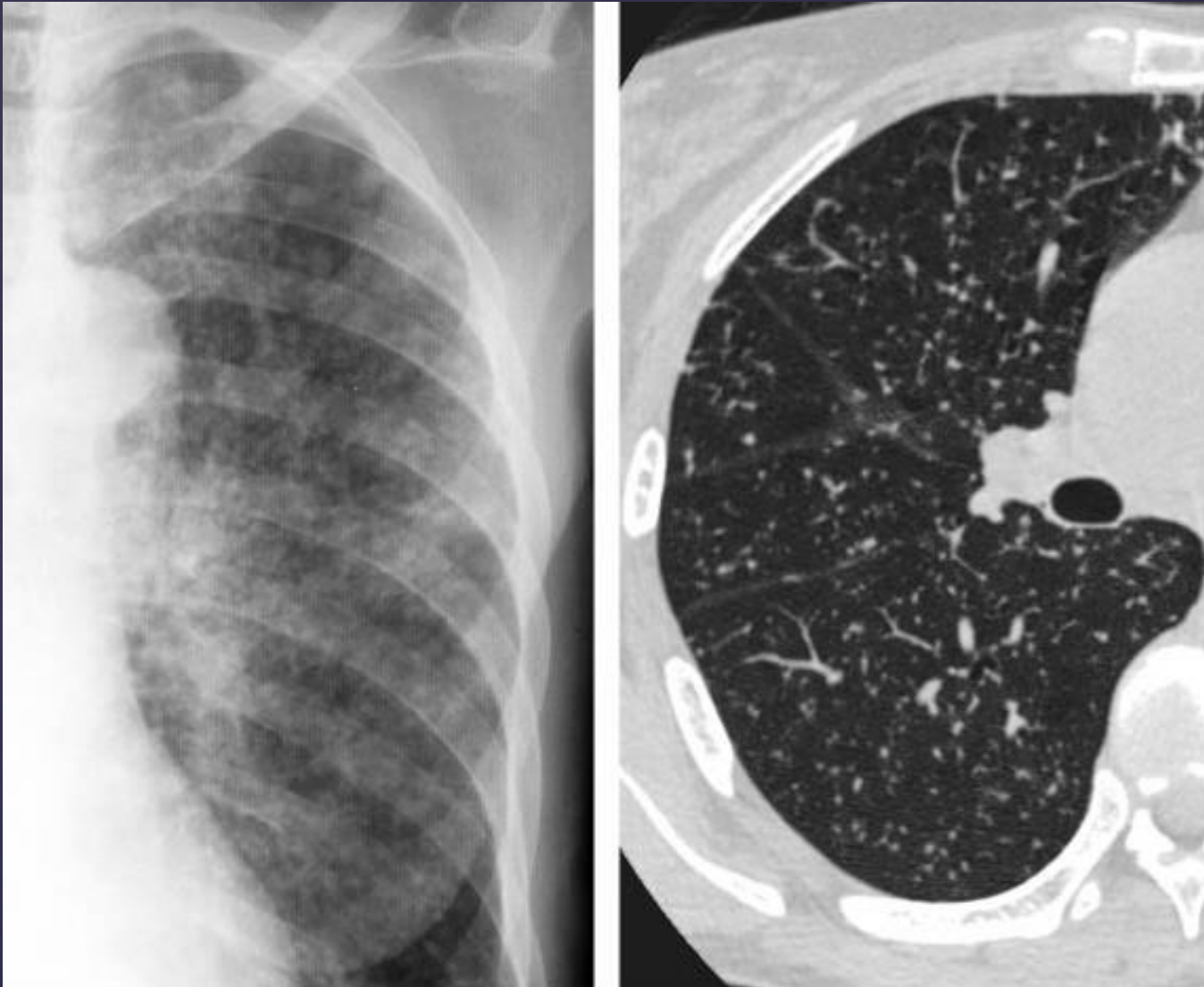

Miliary disease



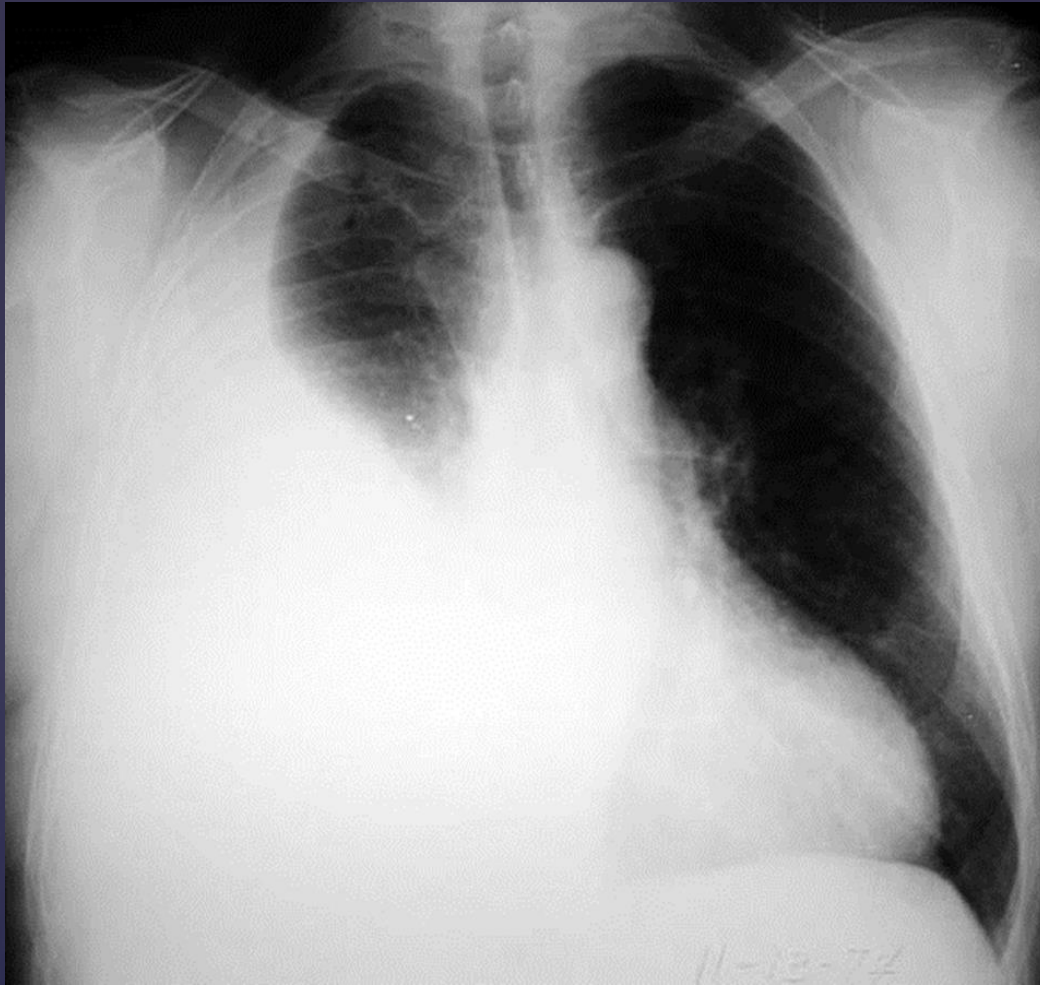

Pleural Effusion

Post Primary Tuberculosis

Parenchymal disease

Airway involvement

Pleural extension





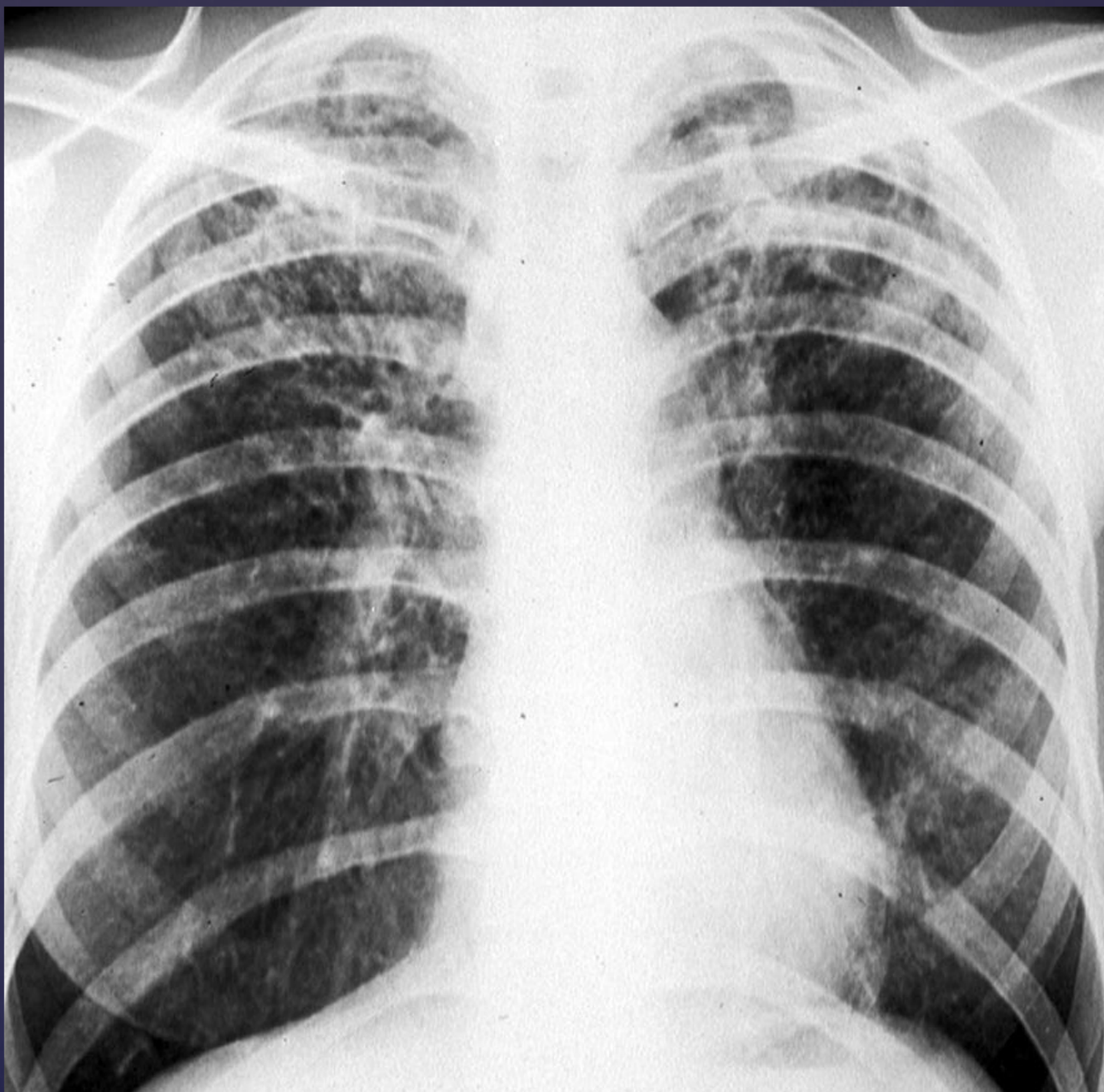

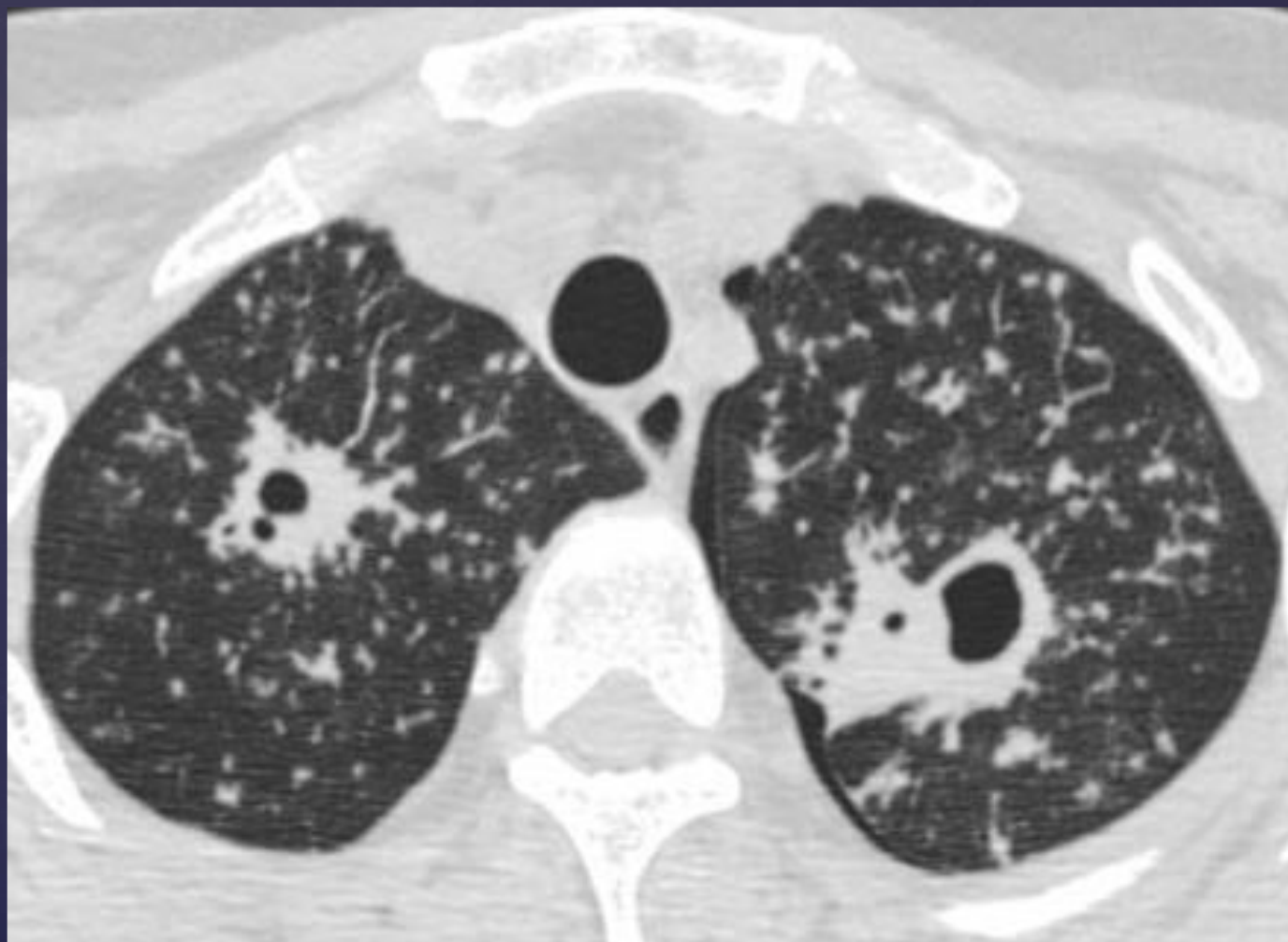

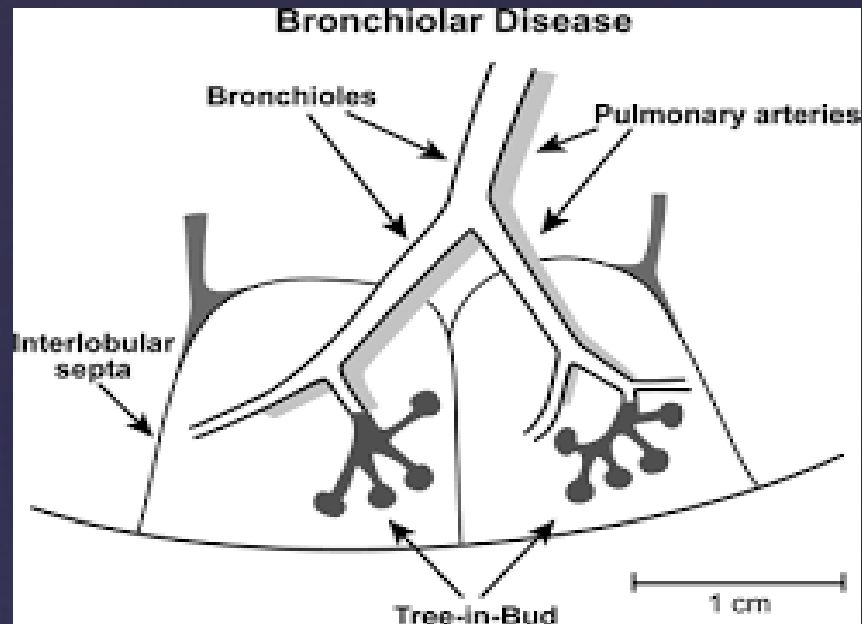

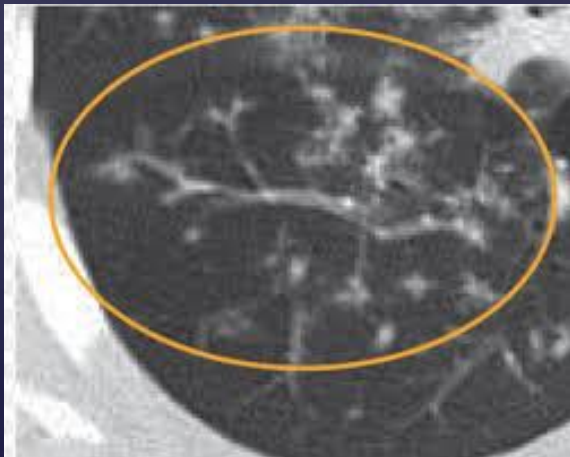

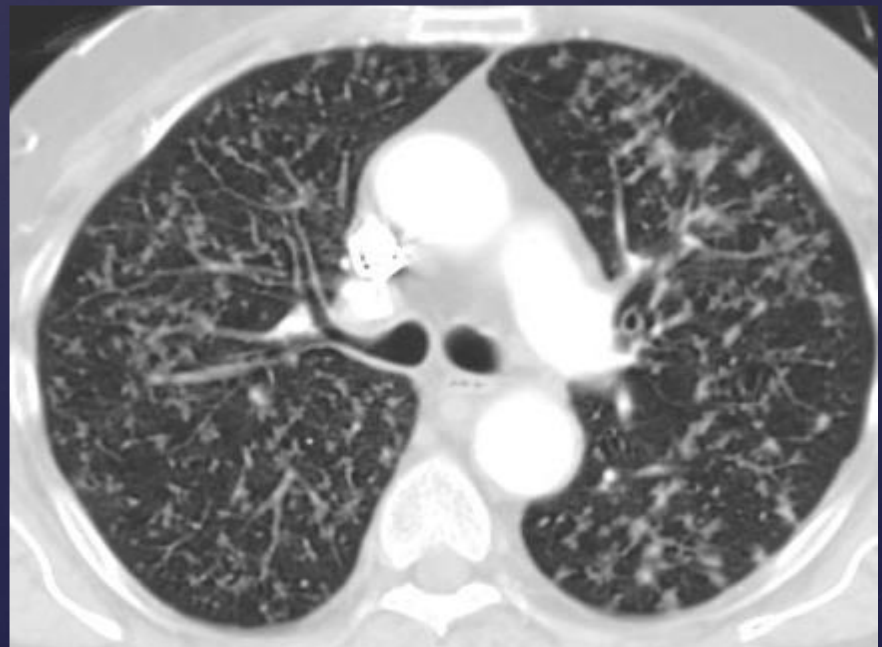

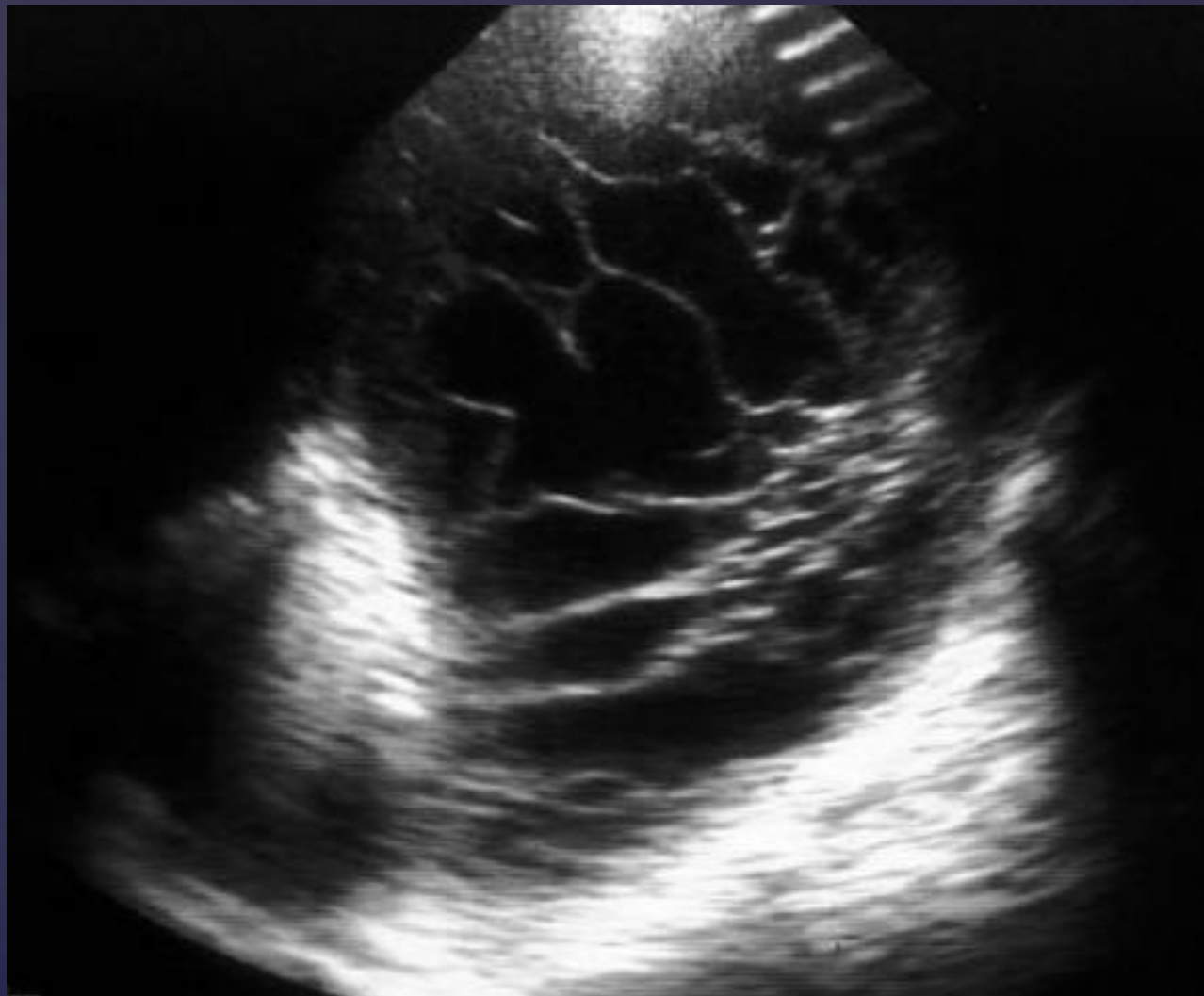

Cardiac Tuberculosis

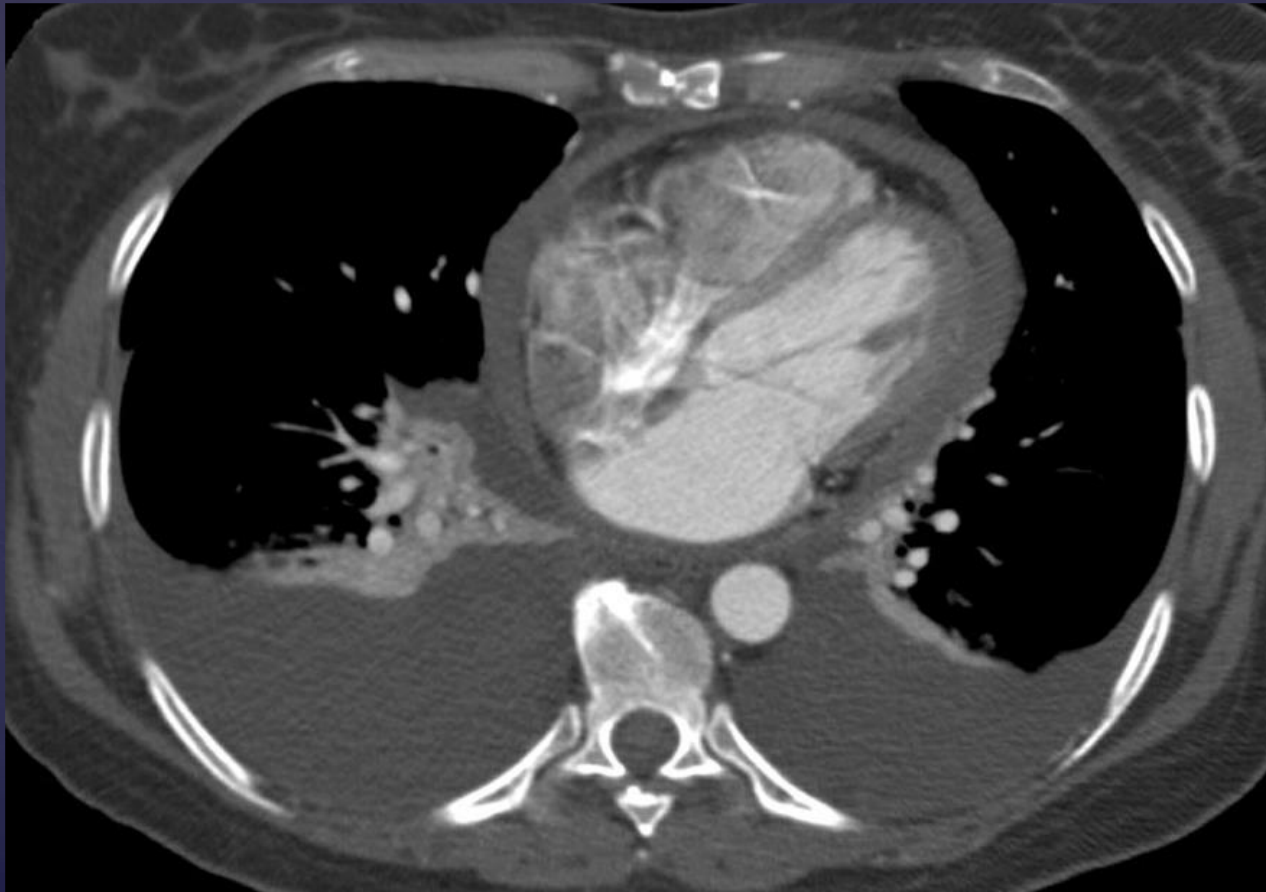

CNS Tuberculosis :
Tuberculous Meningitis
Tuberculomas
Abscess
Miliary tuberculosis
Cerebritis



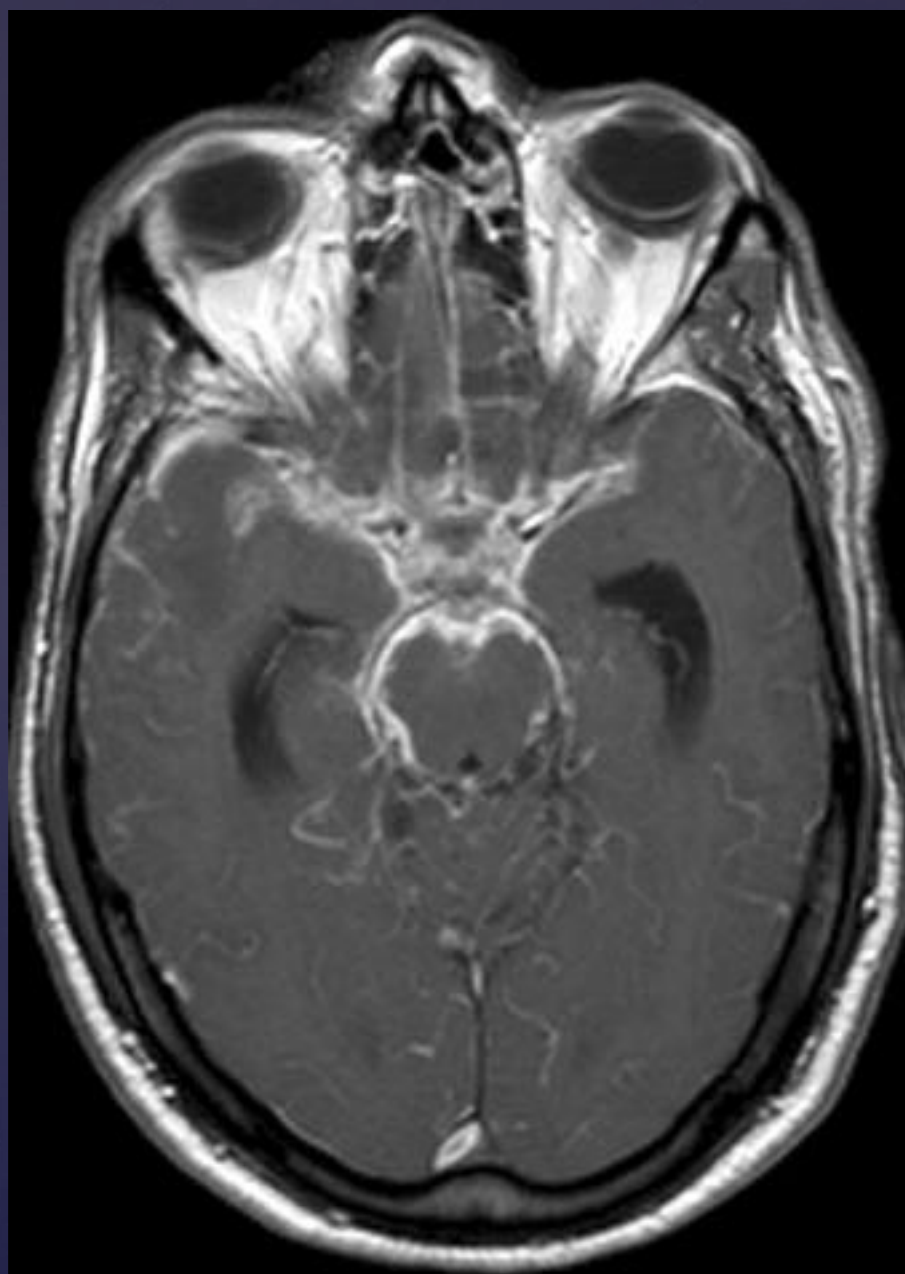

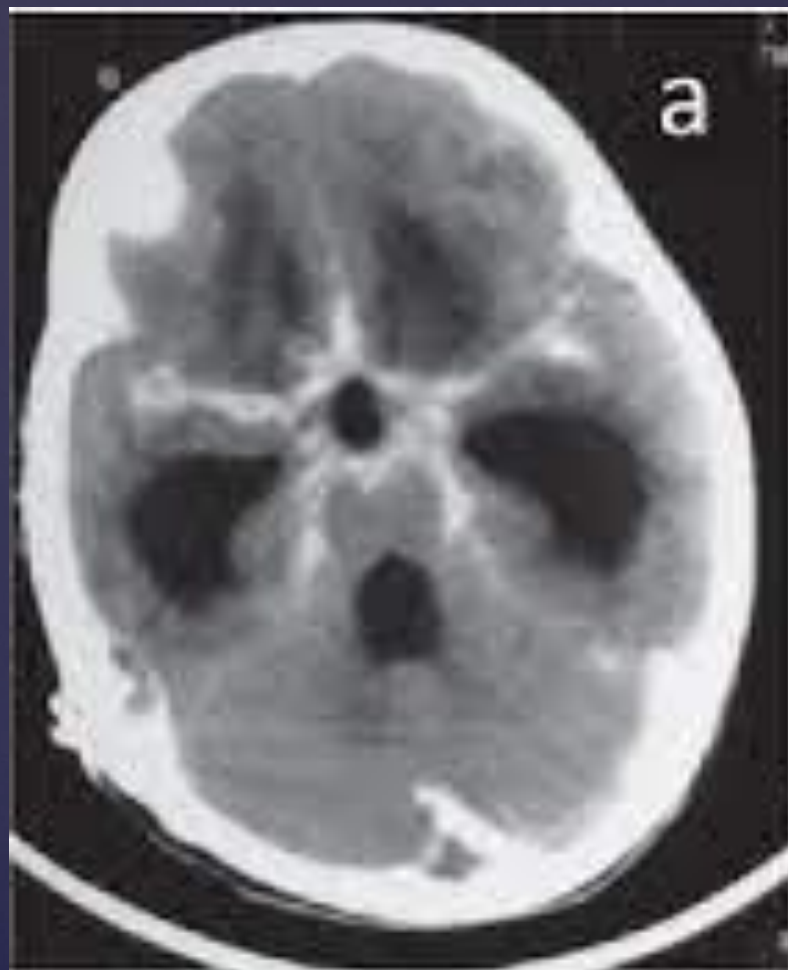

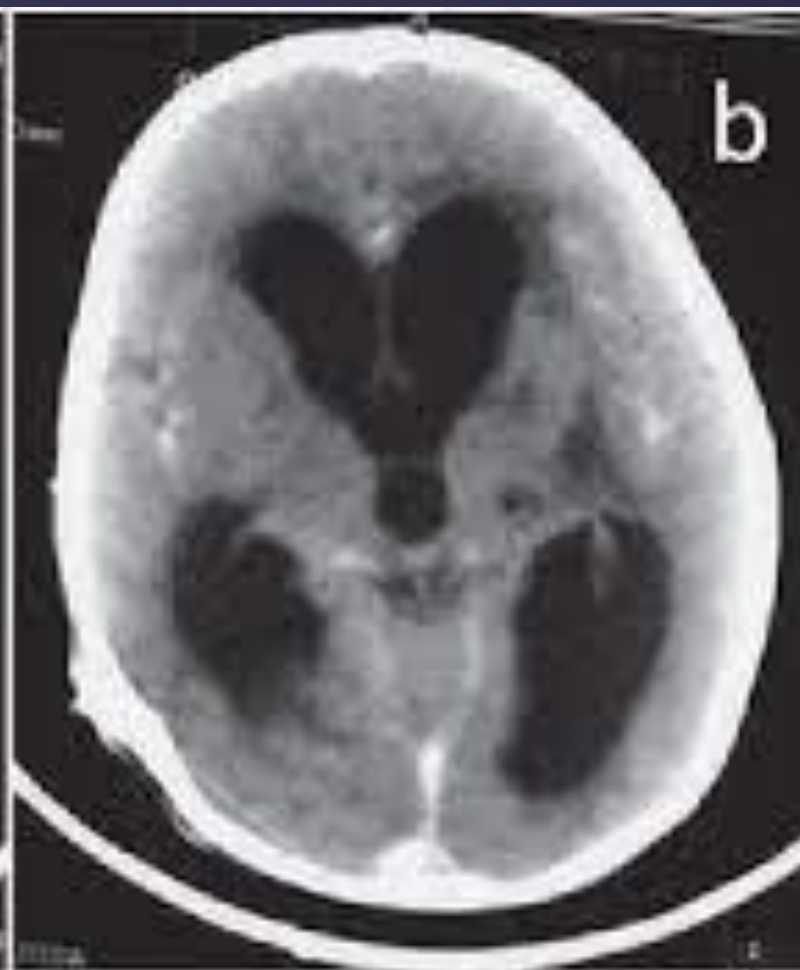

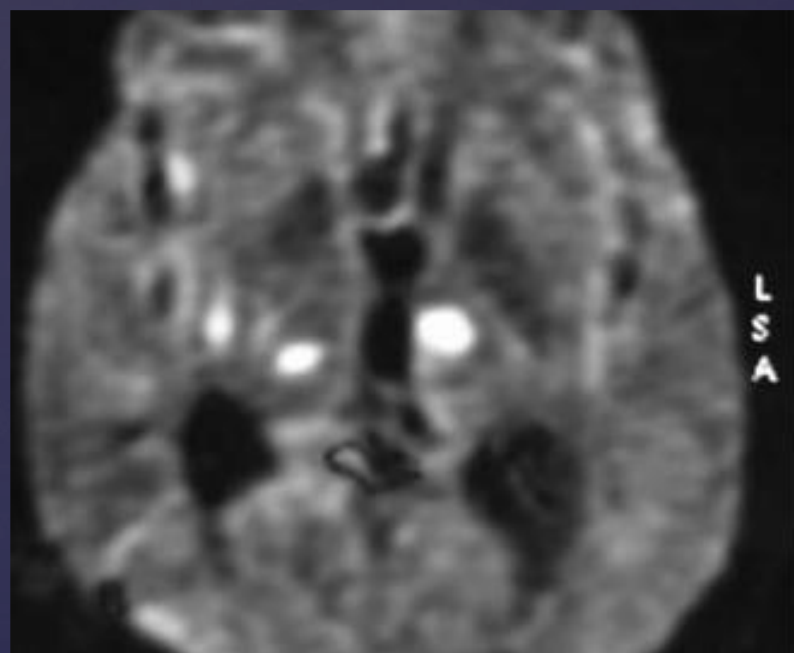

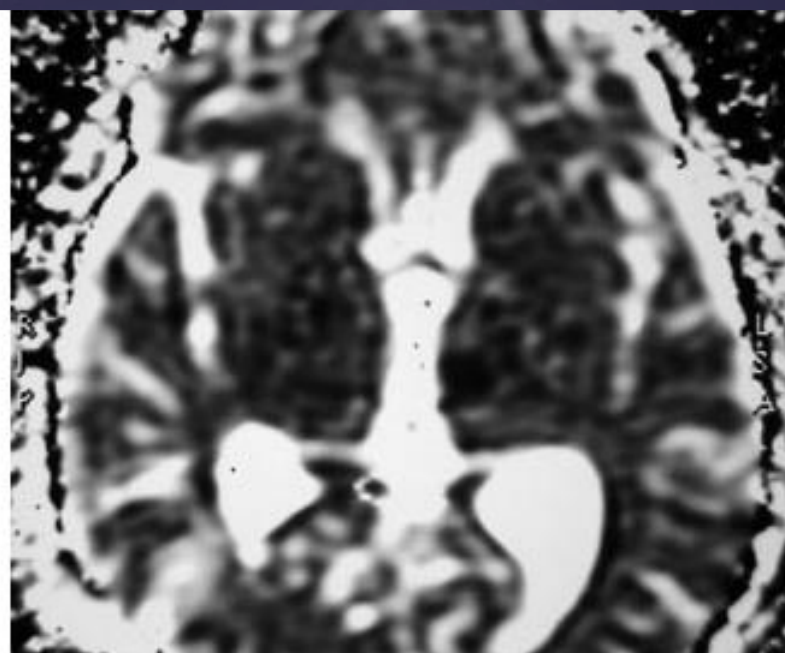

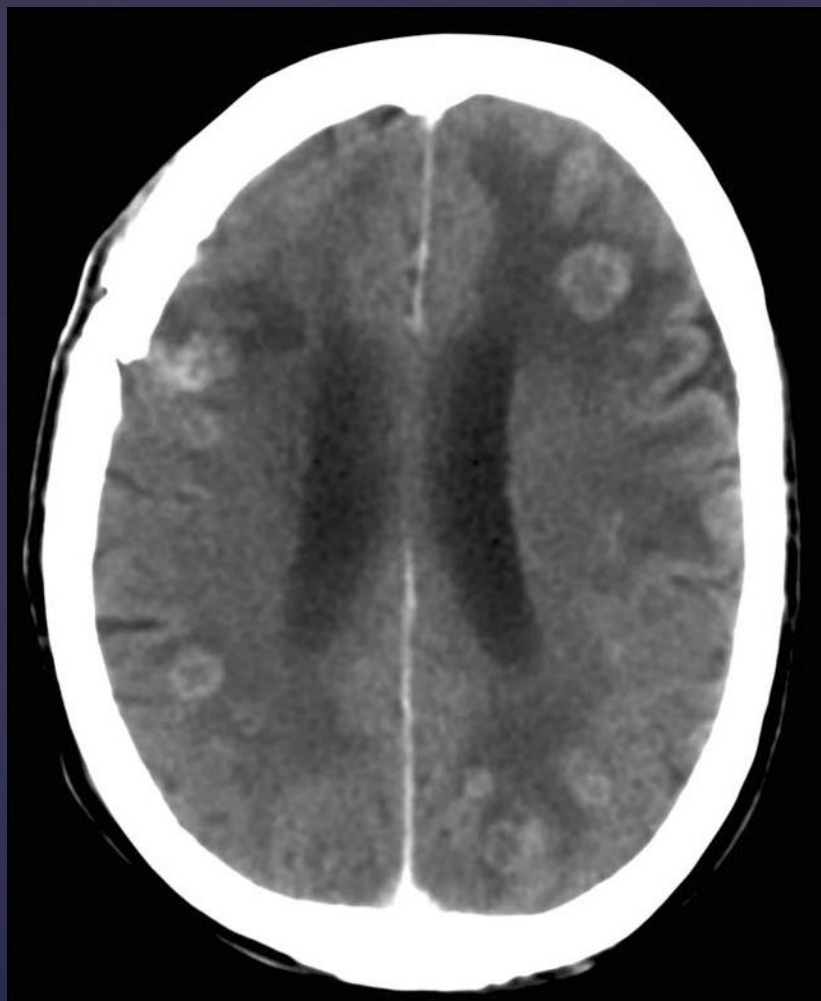

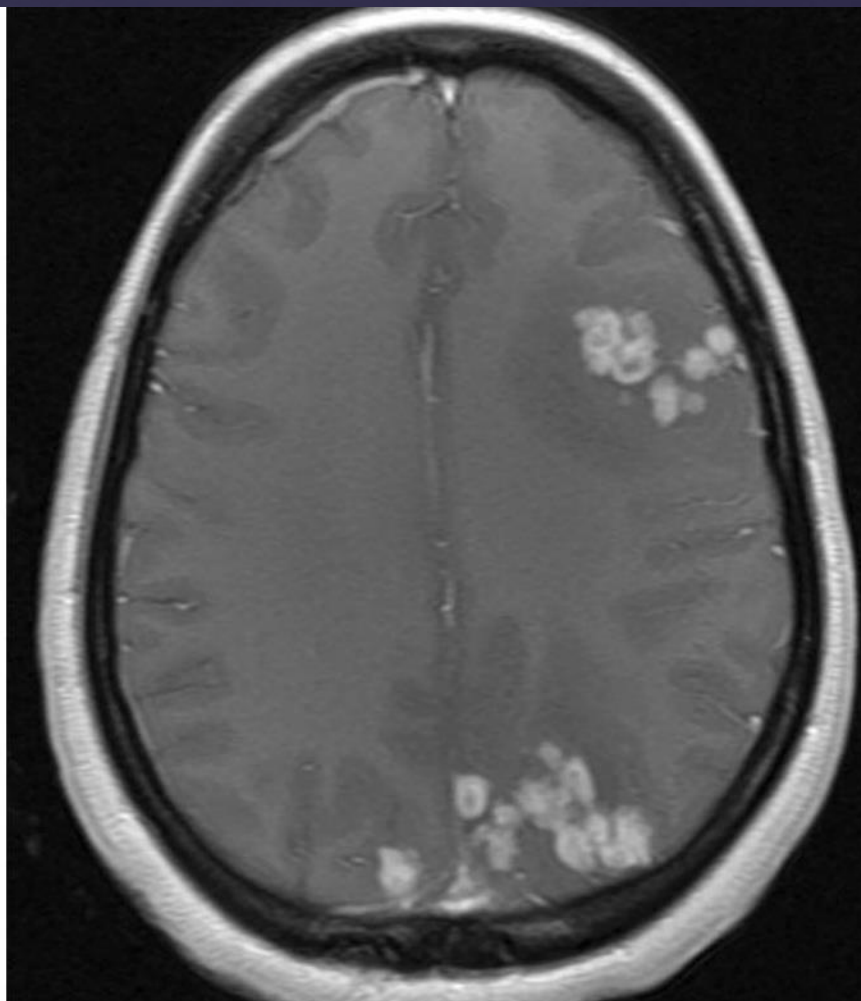

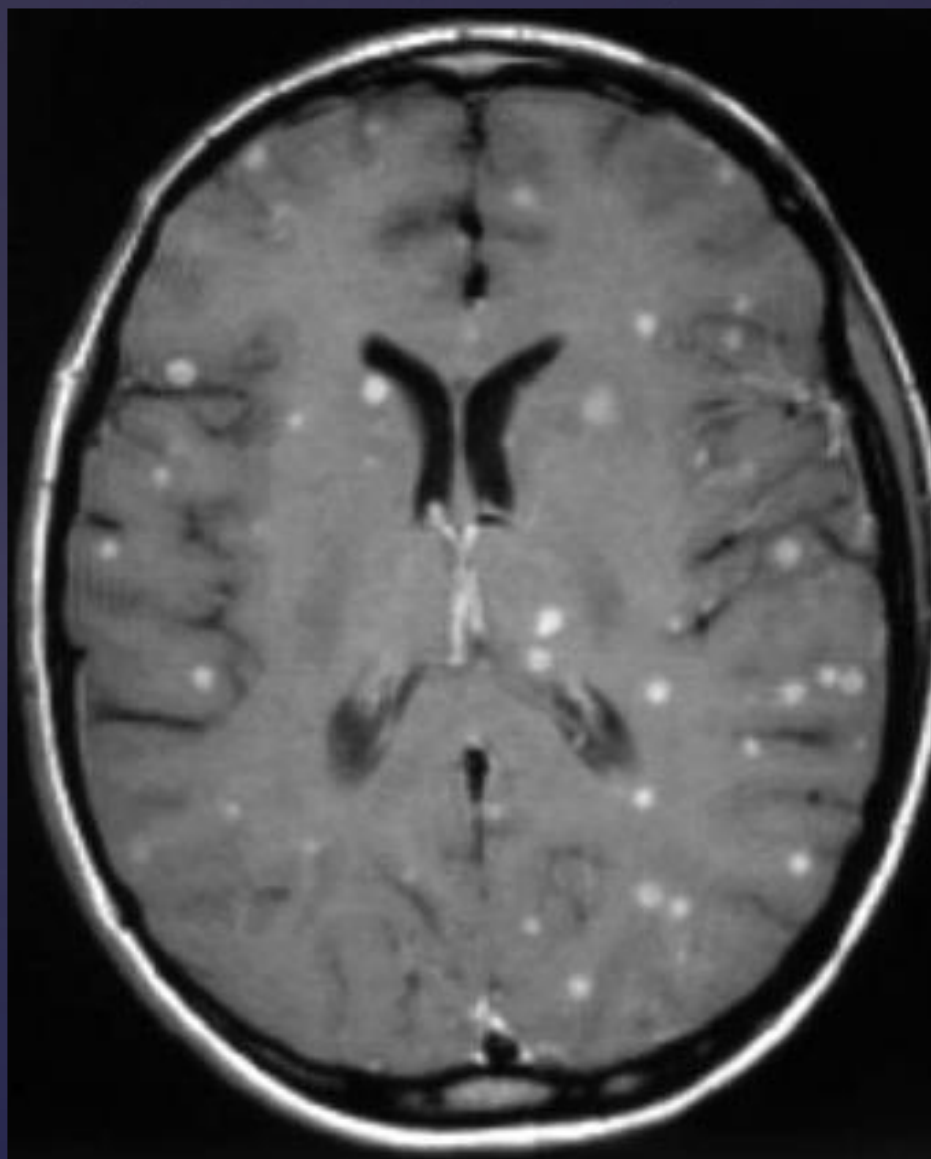

Head and Neck Tuberculosis

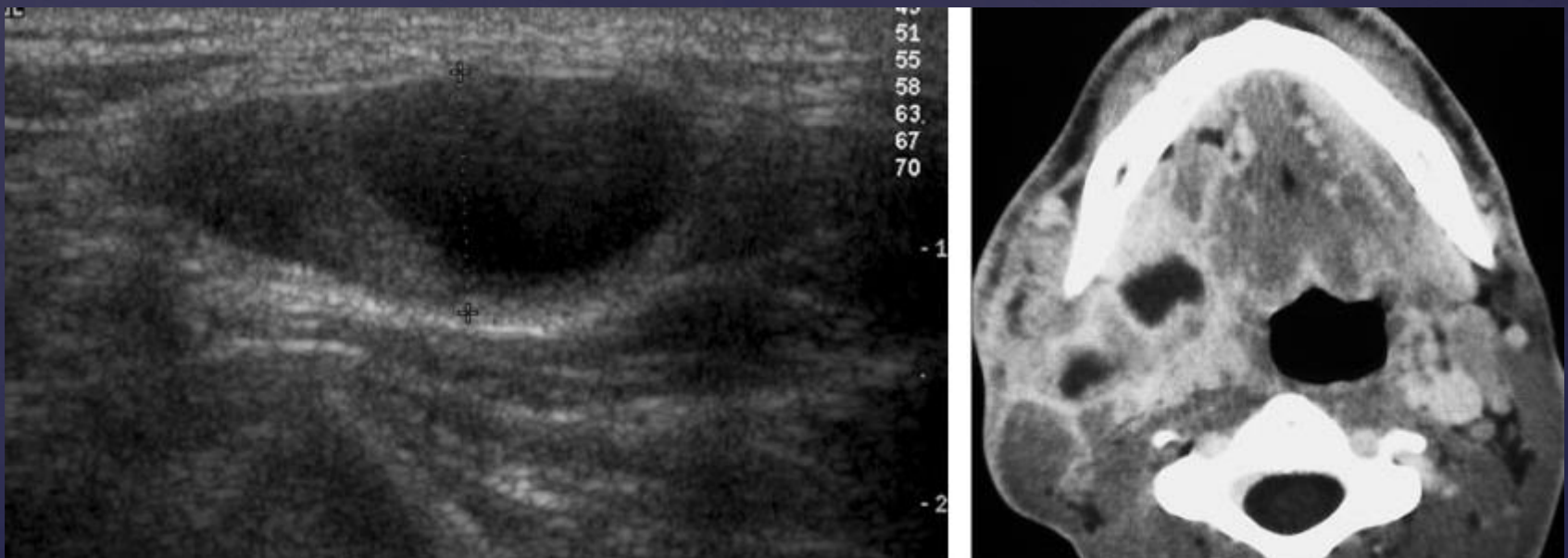

Tuberculous Spondylitis





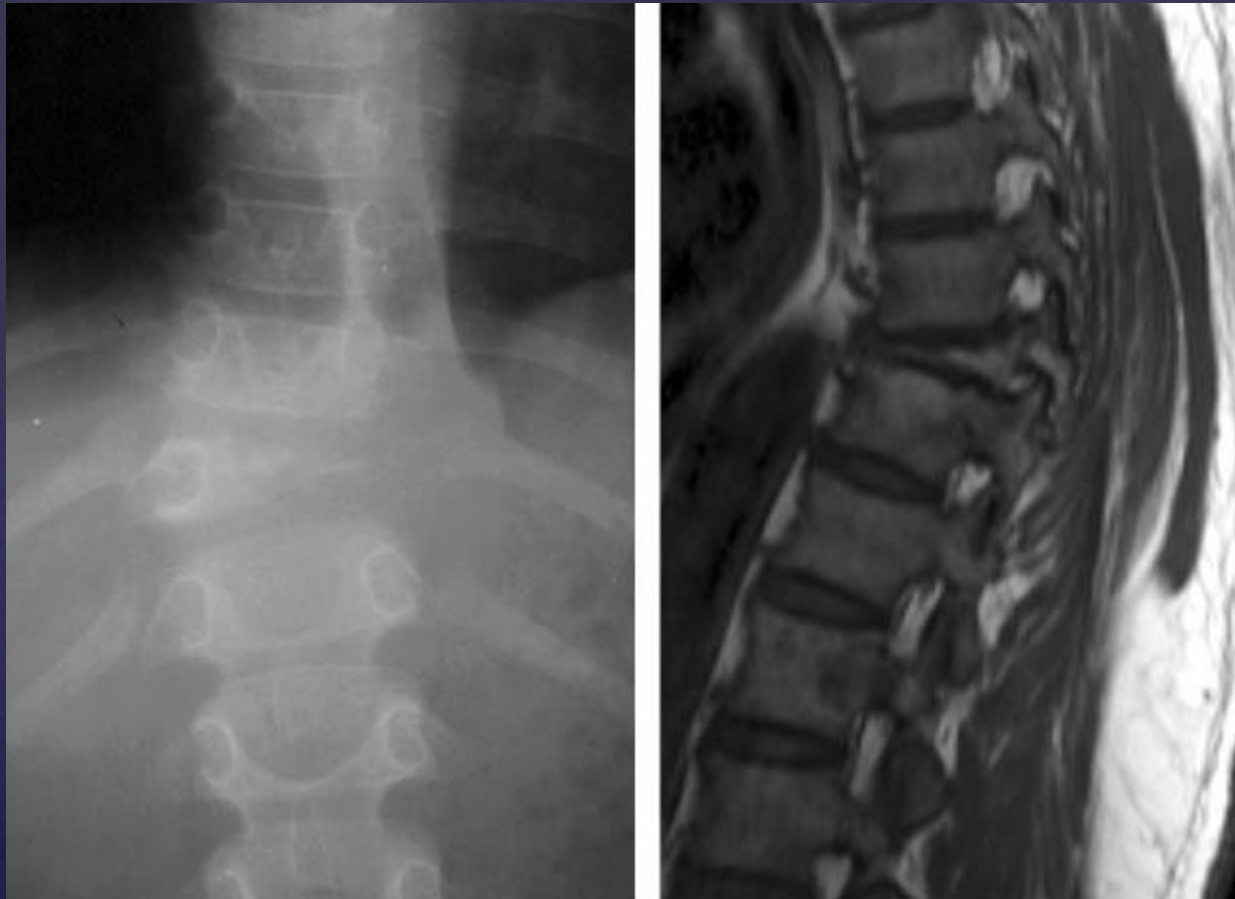

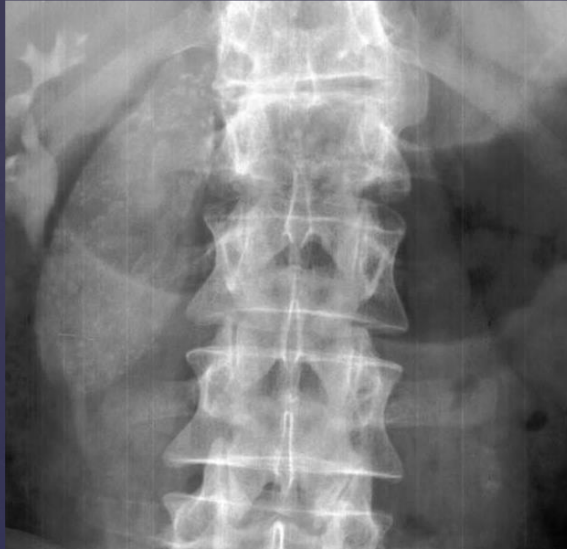

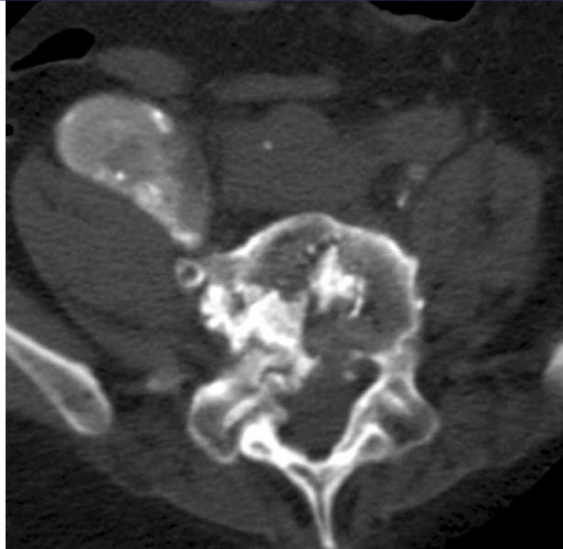

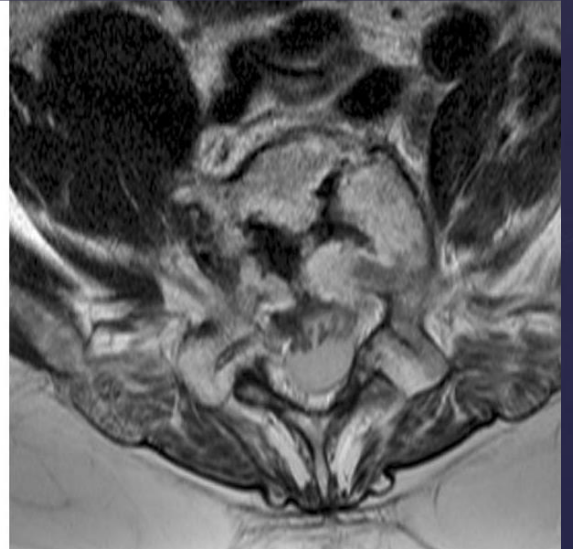

Tuberculous Dactylitis



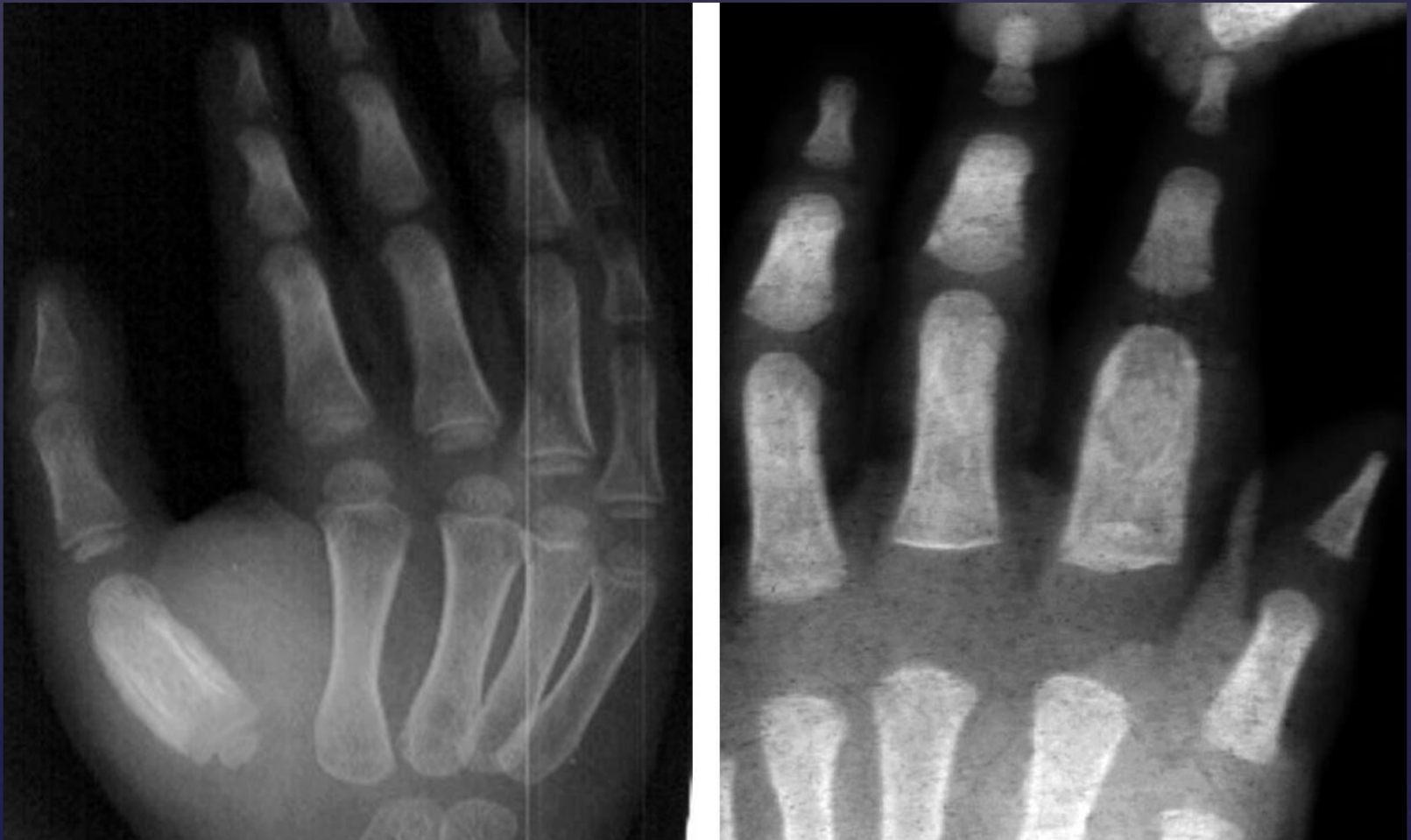

Tuberculous Arthritis



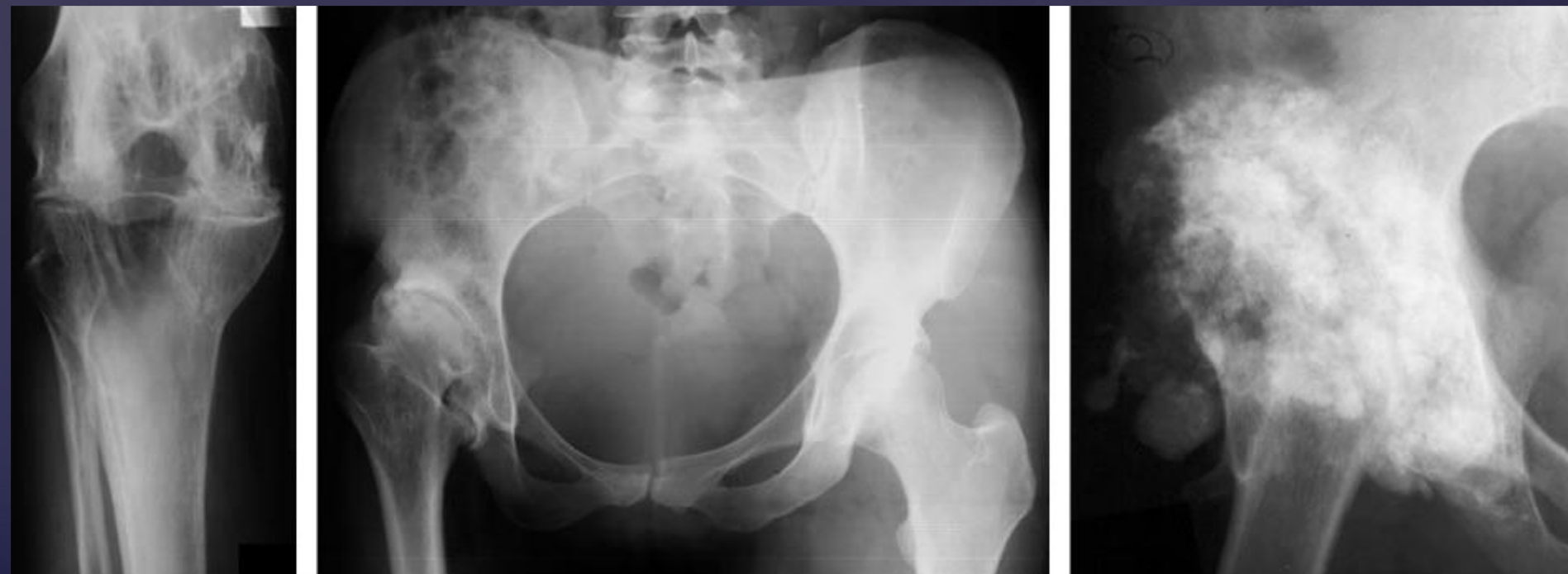

Abdominal Tuberculosis :
Lymphadenopathy
Tuberculous peritonitis
Gastrointestinal Tuberculosis









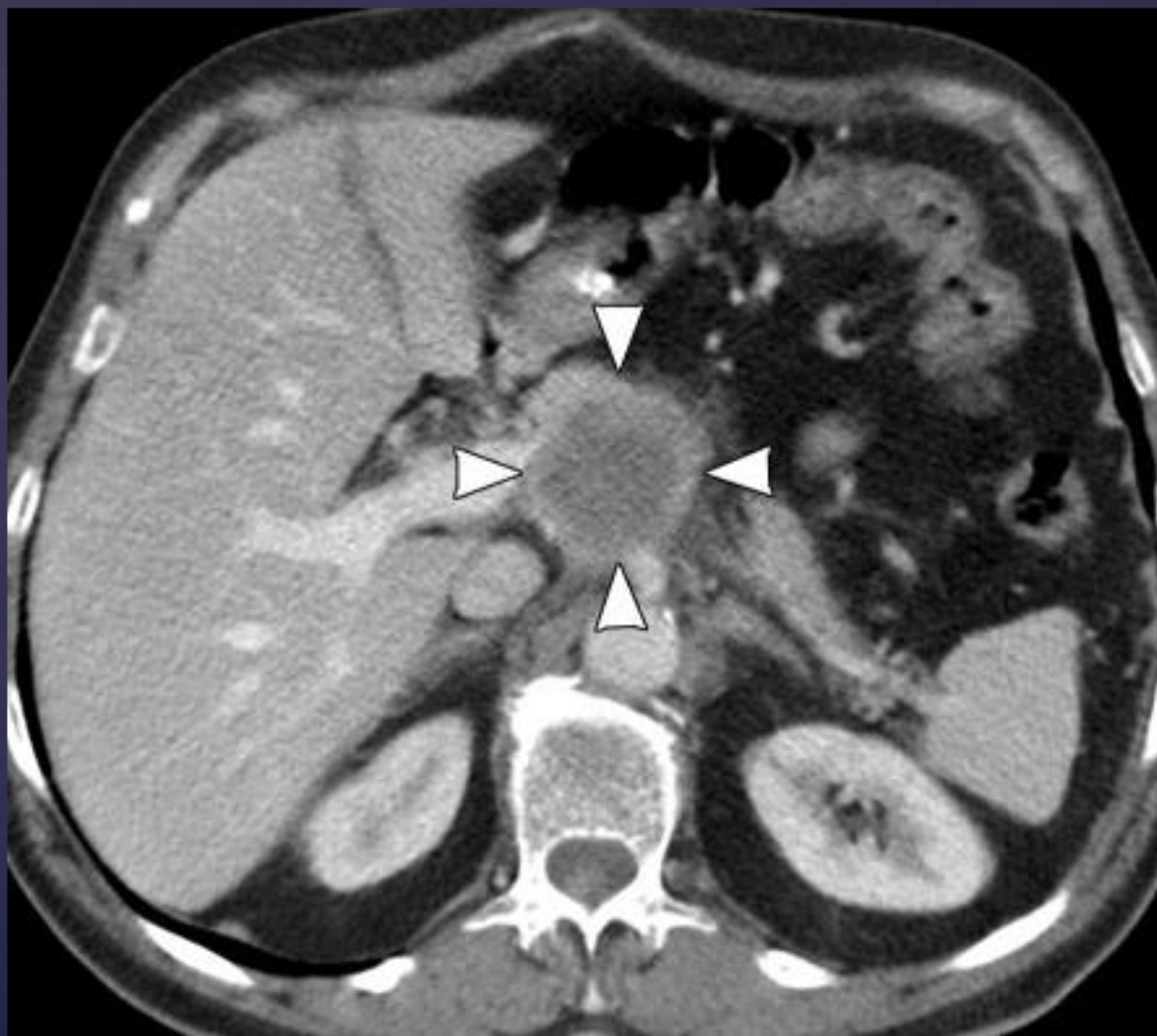

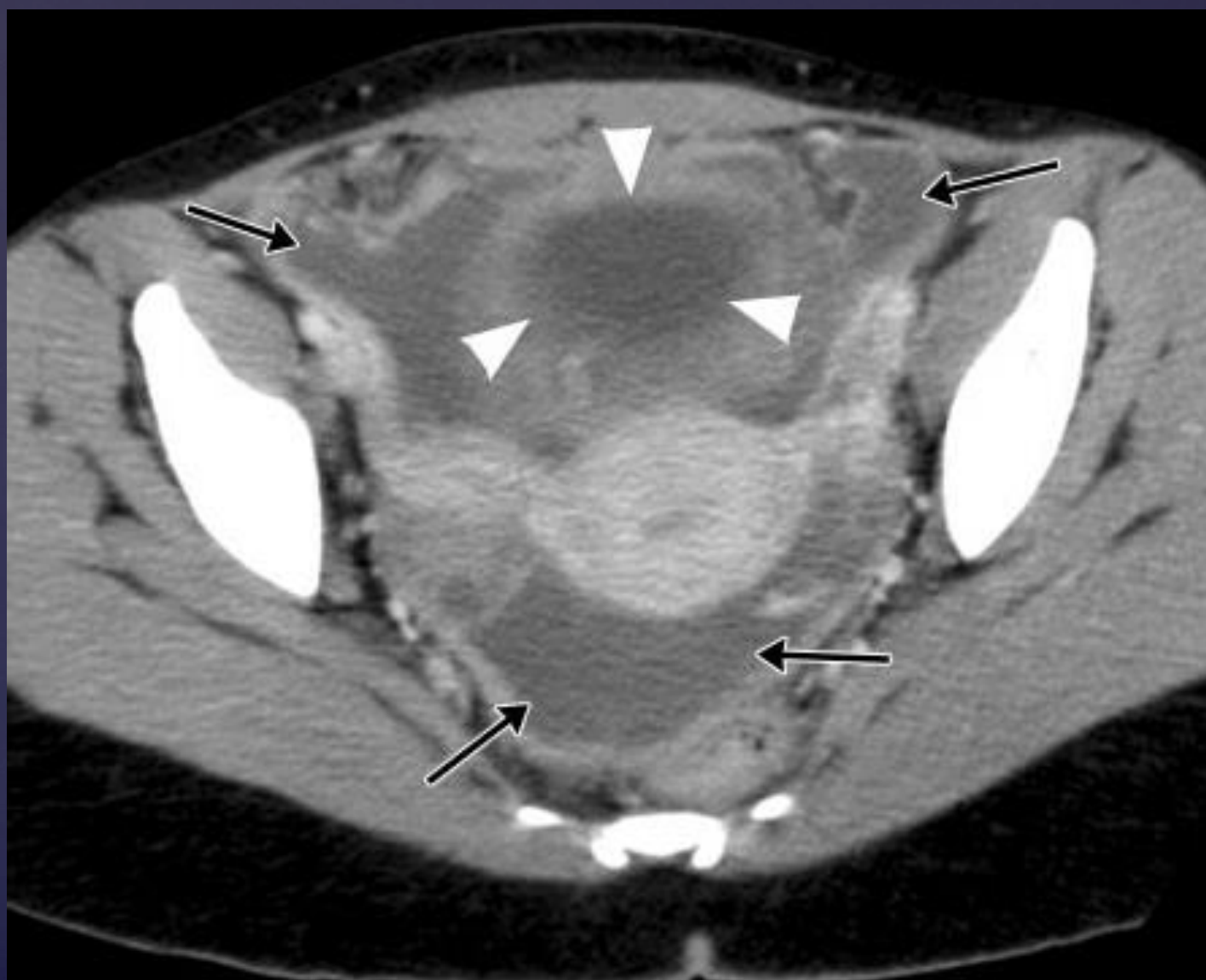

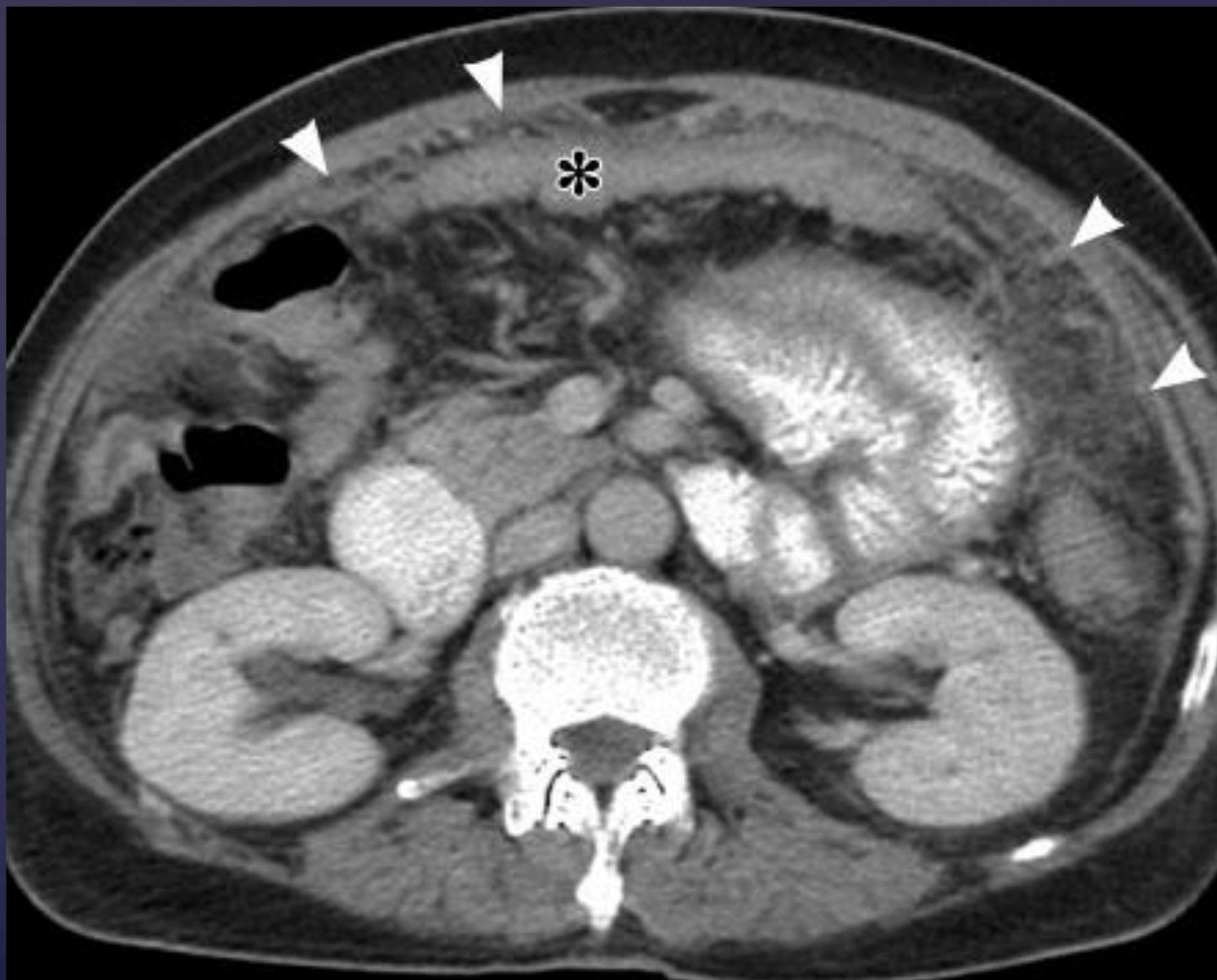

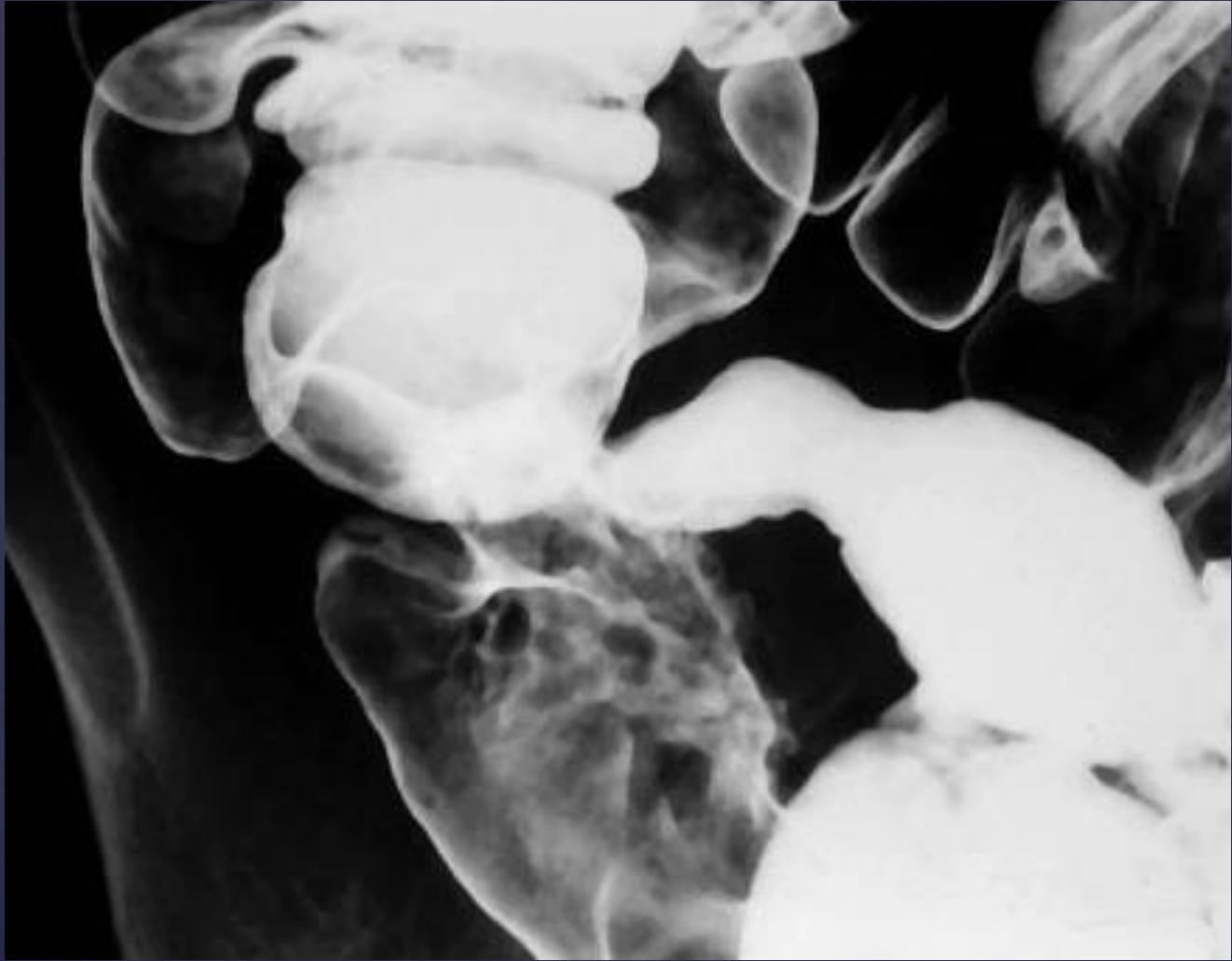

Hepatosplenic Tuberculosis



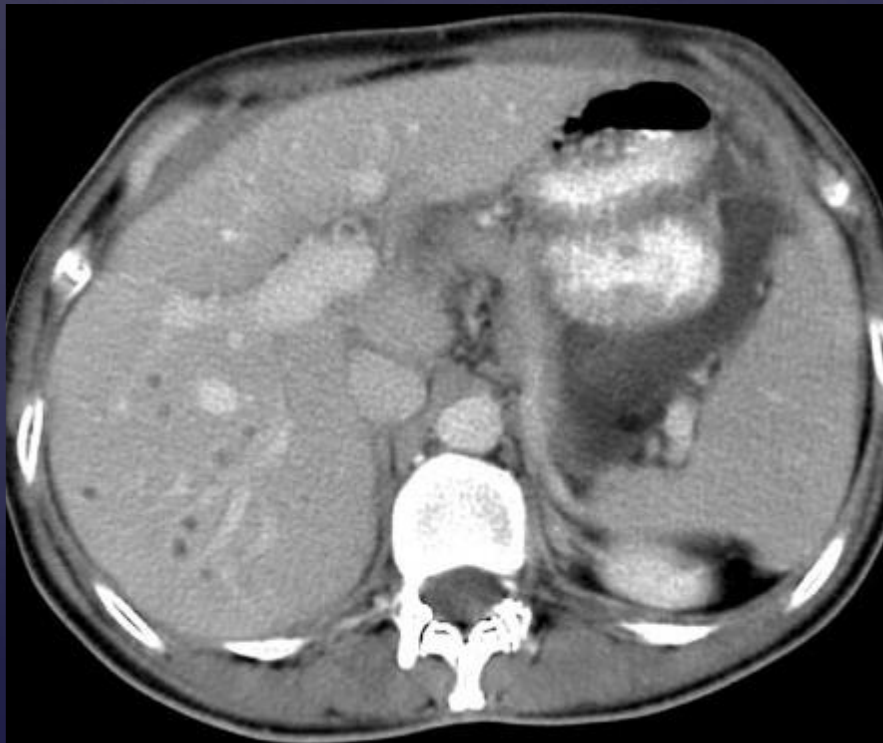

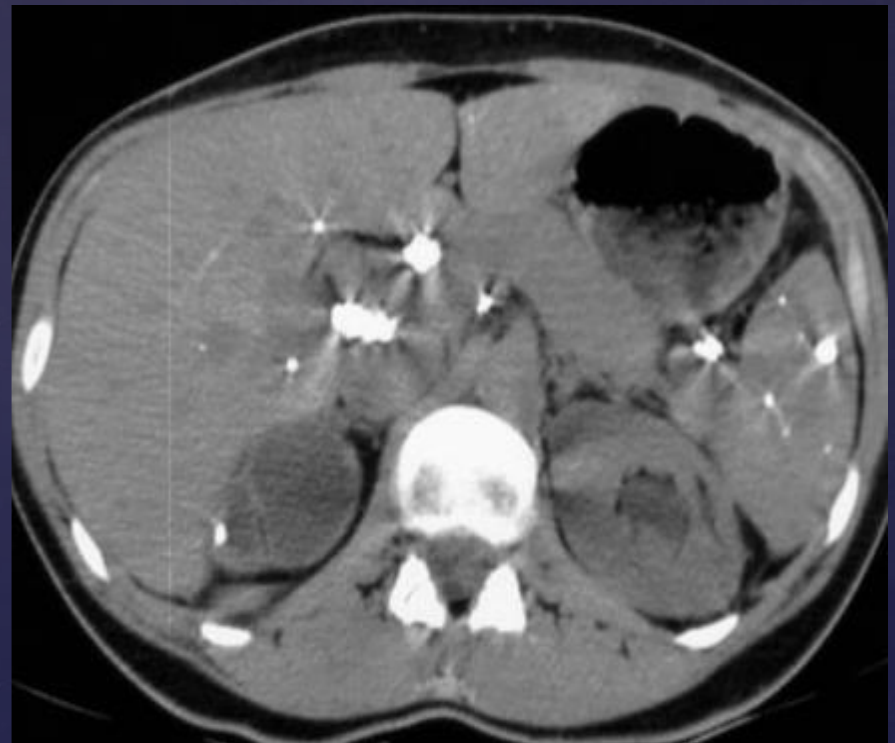

Adrenal Tuberculosis



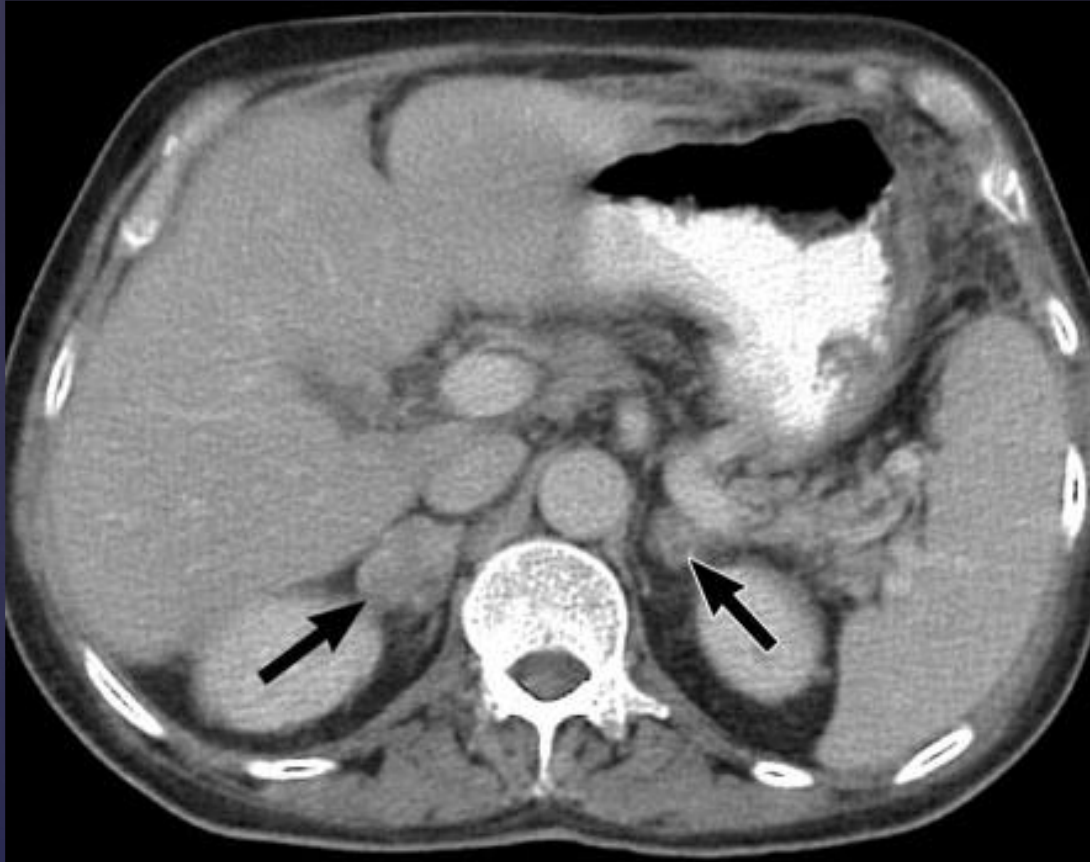

Renal Tuberculosis





